MELASMA

infection

37B-B3

عناوين الحياه

Hyperpigment

MELASMA (CHLOASMA)

Diagnosis :MELASMA

(Causes:مهمه.)-pregnan

-exposure to sunlight.

-Ovarian carcinoma.

-Oral contraceptive

Lesion: PRY (well - demarcated Hyperpigment macules or patches)

DD: -Postinflammatory Hyperpigment

-Actinic lichen planus

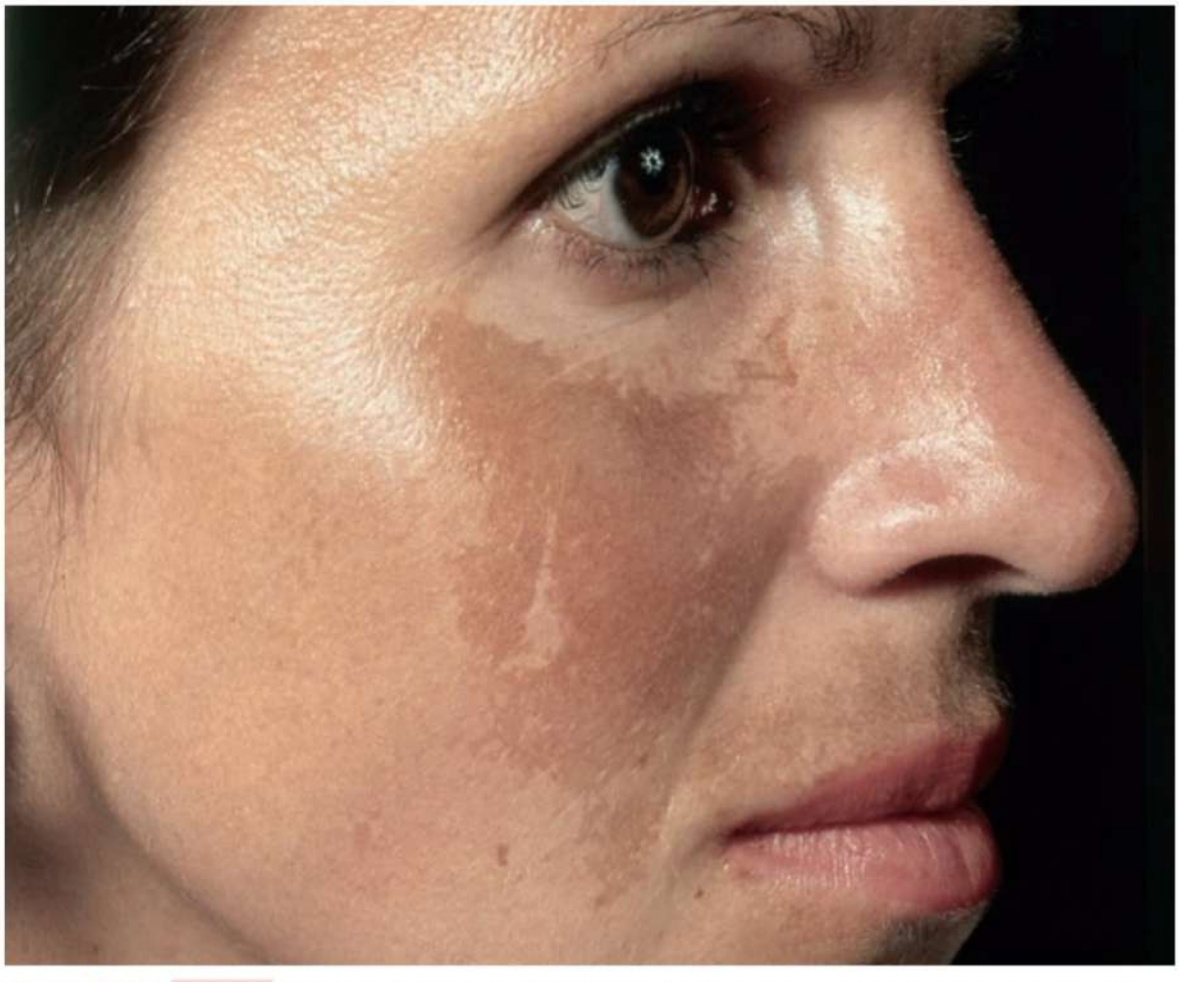

Figure 13-10. Melasma Well-demarcated, hyperpigmented macules are seen on the cheek, nose, and upper lip.